

# International Journal of Chemical Sciences

Research |Vol 19 Issue 5

# Effect of oxytetracycline on immune system of *Cyprinus carpio* during experimental infection with *Areomonas hydrophila*

Nada M Doleib<sup>1,2</sup>, Howayda E. Khaled<sup>3</sup>, Hend M Tag<sup>1,4\*</sup>, Mohamed S. Elnaggar<sup>4</sup>

<sup>1</sup> Department of Biology, College of Science and Arts at Khulais, University of Jeddah, Jeddah, Saudi Arabia;

<sup>2</sup>Department of Microbiology, Faculty of Applied and Industrial Science, University of Bahri, Khartoum, Sudan ;

<sup>3</sup>Zoology Department, Faculty of Science, Suez University, Suez, Egypt;

<sup>4</sup> Zoology Department, Faculty of Science, Suez Canal University, Ismailia, Egypt

**Corresponding author:** Hend MT, Department of Biology, College of Science and Arts at Khulais, University of Jeddah, Jeddah, Saudi Arabia, E-mail: hend taha@science.suez.edu.eg

Received: January 05, 2021; Accepted: February 02, 2021; Published: May 31, 2021

#### Abstract

To investigate the influence of oxytetracycline (OTC) used as feed additives on the immune response to *A. hydrophila* vaccine, the fish inoculation test was applied. Experimental feeds containing OTC, and the basal diet lacking antibiotics were examined. After feeding trial, 40 fish of each treatment were immunized with the vaccine, and 20 fish in each group were then challenge-exposed to a virulent strain of *Areomonas hydrophila* (*A. hydrophila*) 28 days after vaccination. Organs of *Cyprinus carpio* treated with OTC exhibited a varying degree of histopathological changes. There was depletion in hematopiotic and lymphatic tissue besides congestion in the head kidney, trunk kidney, and spleen. Kidney lesions included reducing Bowman's space, atrophy of glomerulus, necrotic renal tubules, and hemorrhage between the tubules. Vaccinated OTC-treated fish showed severe lesions as compared with the vaccinated fish. *A. hydrophila* challenged OTC-treated groups either vaccinated or non-vaccinated, showed severe lesions compared with the challenged untreated fish. In contrast, the vaccinated and untreated group showed minimal lesions, which revealed that the fish fed antibiotic-free diets developed significant protective responses to live bacterial challenge 28 days post-vaccination. While the fish feed OTC-supplemented diet showed no protection due to the immunosuppression effect of subtherapeutic treatment for 12 weeks.

Keywords: oxytetracycline, hematology, histopathology, lymphoid organs, Cyprinus carpio, bacterial infection

# Introduction

Antibiotics are used against a wide range of bacterial species to help prevent many infectious diseases, which improves public health and saves many lives [1]. Antibiotics have many negative impacts on public health, considering; its overuse and misuse [2]. One of its essential hazards is immunomodulatory effects [3]. In animal agriculture, approximately 15.4 million pounds of antibiotics are used each year [4]. There are three categories of use; feed antibiotics, over-the-counter drugs, and veterinary prescriptions. The administration of antibiotics for the treatment of existing disease conditions is termed therapeutic. In contrast, the use of antibiotics when the risk of disease is high is considered prophylactic, and antibiotics doministration for enhanced production is termed subtherapeutic [5]. Stokstad and Jukes [6] first reported the benefits of using antibiotics for growth promotion when chickens exposed to small chlortetracycline doses grew more rapidly than non-exposed chickens. At sub-therapeutic levels, antibiotics are helpful in: (1) improving growth, (II) reducing the risk of disease, (III) improving digestion, (IV) fattening domestic animals, and (V) decreasing time and the amount of feed needed to reach slaughter weight [7]. Several antimicrobial classes are approved for use in food animals, including beta-lactams (e.g., penicillin, ampicillin, and cephalosporin), tetracyclines (e.g., oxytetracycline, tetracycline, and chlortetracycline), aminoglycosides (e.g., streptomycin, neomycin, and gentamicin), macrolides (e.g., erythromycin), lincosamides (e.g. lincomycin and pirlimycin), and sulfonamides (e.g., sulfamethazine) [8,9].

Subtherapeutic amounts of tetracyclines are used in certain countries as feed additives for animal husbandry's growth promotion, e.g., in calves, chickens, turkeys, and sheep [10, 11]. Subsequently, they were widely applied in animal husbandry thanks to improving the feed intake ratio [12]. Orally ingested antibiotics promote the growth and efficiency of agricultural animals. The effect can include gain but often is limited to feed efficiency effects only. The mechanism of action must be focused on the gut because some of these antibiotics are not absorbed. Following early demonstrations that oral antibiotics do not have growth-promoting effects in germ-free animals [13], studies of the mechanism for growth promotion have focused on interactions between the antibiotic and the gut microbiota. Thus, the direct effects of antibiotic growth promoters (AGP) on the microflora can be used to explain decreased competition for nutrients and reduction in microbial metabolites that depress growth [14].

*Aeromonas hydrophila* is the causative agent of motile aeromonad septicemia, found in a wide variety of freshwater fish species [15, 16]. Motile aeromonad septicemia outbreaks are common all over the world [17]. Outbreaks of motile aeromonad septicemia usually occur only when the fish are immunocompromised by stresses such as overcrowding or concurrent disease [18]. *A. hydrophila* produces several virulence determinants, including cytotoxins and enterotoxins [19] and a repertoire of enzymes that digest cellular components, mostly proteases and hemolysins (Leung and Stevenson, 1988). The usual methods for controlling the fish disease are vaccination for prophylaxis and antimicrobial therapy for the treatment [20]. Like other vertebrates, the long-term use of antimicrobial compounds affects the immune system in fish. The Present study was designed to investigate the effect of long-term exposure of oxytetracycline on health status of *Cyprinus carpio* via hematological and histopathological examination.

#### **Materials and Methods**

#### **Experimental animals**

Eighty Fingerlings Cyprinus carpio of 6 weeks old; the weight of 25±3 g were purchased from Central Laboratory of Aquaculture

Research (CLAR), Suez Canal University, Faculty of Agriculture. The specimens were acclimatized to the laboratory condition in well-aerated dechlorinated water for ten days before beginning the experiment.

# **Experimental design**

As shown in table (1), fishes were divided into 8 groups (n=10). G1: Control group received basal diet, G2: fed pellets medicated with oxytetracycline at a predetermined rate (4% of body weight) every day for 12 weeks, diet, G3: received basal diet and vaccinated with *A. hydrophila* bacterin, G4: fed pellets medicated with oxytetracycline at a predetermined rate (4% of body weight) every day for 12 weeks and vaccinated with *A. hydrophila* bacterin, G5: received basal diet and experimentally infection with *A. hydrophila*. G6: fed pellets medicated with oxytetracycline at a predetermined rate (4% of body weight) every day for 12 weeks and experimentally infected with *A. hydrophila*. G7: received a basal diet and experimentally infection with *A. hydrophila*. G7: received a basal diet and experimentally infection with *A. hydrophila*. G8: fed pellets medicated with oxytetracycline at a predetermined rate (4% of body weight) every day for 12 weeks and experimentally infected with *A. hydrophila*. G7: received a basal diet and experimentally infection with *A. hydrophila* after 7 days of vaccination. G8: fed pellets medicated with oxytetracycline at a predetermined rate (4% of body weight) every day for 12 weeks and experimentally infection with *A. hydrophila* after 7 days of vaccination.

# **Isolation of bacteria**

Shotts and Rimler [21] designed a differential medium for selective isolation of motile aeromonads to facilitate the recovery of motile aeromonads upon primary isolation. The isolated colonies were picked up and streaked onto the surface of tryptic soy agar (TSA). The isolated bacterial was identified by culture morphology, Gram-stain, and biochemically [22, 23]. The colonies that showed a typical TSI reaction (Trible Sugar Iron) and positive for cytochrome oxidase test, oxidation and fermentation reaction of glucose and catalase test were confirmed as *A.hydrophila*.

Group	Type of treatment	Treatment code	Tested conc. of antibiotic	Conc. of challenge species and/or vaccine		
1.	Control	Control				
2.	Treated with OTC	OTC	100 mg/ kg diet			
				0.1 ml saline/fish I/P		
3.	Vaccination with A. hydrophila bacterin	VAC		0.1 ml bacterin /fish I/P		
4.	Treatment with OTC and Vaccination with A. hydrophila bacterin	OTC+VAC	100 mg/ kg diet	0.1 ml bacterin /fish I/P		
5.	Experimental infection with A. hydrophila	IFN		0.1 ml of 16 hours tryptic soy broth (10 <sup>8</sup> CFU/ml A. hydrophila.)		
6.	Treatment with OTC and Experimental infection with <i>A. hydrophila</i>	OTC+INF	100 g/ kg diet	0.1 ml of 16 hours tryptic soy broth (10 <sup>8</sup> CFU/ml A. hydrophila.)		
7.	Experimental infection with <i>A. hydrophila</i> after vaccination of non-treated group	INF+VAC		0.1 ml of 16 hours tryptic soy broth (10 <sup>8</sup> CFU/ml A. hydrophila.)		
8.	Experimental infection with <i>A. hydrophila</i> after vaccination of OTC treated group	OTC+VAC+I NF	100 / kg diet	0.1 ml of 16 hours tryptic soy broth (10 <sup>8</sup> CFU/ml <i>A. hydrophila.</i> )		

# Vaccine preparation

A. hydrophila strain was cultivated in one liter of Trypticase soy broth (TSB) and incubated at 35°C for 48 hours. The bacterial

cultures were inactivated by formalin's addition to give a final concentration of 0.3% and were held at room temperature overnight. The broth culture was harvested by centrifugation at 4000 r.p.m. for 15 min. and washed three times with sterile saline solution. The preparation was held at 4 °C until used [24].

#### The sterility test

It was done by cultivation of the prepared vaccine on Rimler-Shotts agar and Trypticase soya agar and then incubated at 28 °C for 24 hours. The cultures were examined for bacterial growth [25].

#### Hematological studies:

Blood was collected at the end of the trial (week 12) from the caudal peduncle of fishes as described by Stoskopf [26] and Joshi et al. (2000). The blood samples were dispensed into tubes containing sodium heparin anticoagulant. Hemoglobin was estimated by cyanomethemglobin method described by Drabkin [27]. Red blood cells (RBC) were counted by Neubauer's improved hemocytometer using Hyem's solution as a diluting fluid [28]. For packed cell volume (PCV) micro-hematocrit centrifuge was employed, the heparinized capillary tubes were centrifuged at 12.00 r.p.m. and PCV was estimated by particular scale [29], mean corpuscular hemoglobin concentration (MCHC); mean corpuscular hemoglobin (MCH) and mean cell volume (MCV) were calculated respectively using a standard formula described by Dacie and Lewis (1991).

White blood cells (WBC) were counted by Neubauer's improved hemocytometer using Dacies solution as a diluting fluid. 4 large (1sq mm) corner squares of the hemocytometer were counted under the microscope (Olympus) at 1000 X. the total number of WBC was calculated in  $\mu$ L x 103 [29]. For the differential count, a dry fixed blood film by methyl alcohol was stained by Giemsa's stain. WBC was counted until 200 WBC on blood smears. The percentage of each WBC type was multiplied by the total WBC count to obtain absolute differential cell counts. This method of manually determining total WBC and the differential count has been recommended for fish blood [26] because nucleated RBC prevents accurate enumeration using automated analysis [30].

#### Determination of serum IgM (mg/ml):

The IgM level was determined by using Turbox immunoglobulin M assay obtained from Orion Corporation Orion Diagnostica, Finland (Catalog no. 67567).

# Histopathological examination

At the end of the experimental period, 5 fish from each group were sacrificed. Pieces of the head kidney, kidney, and spleen were carefully excised, rinsed in physiological saline solution, and fixed in aqueous Bouin's solution for 24-30 h. Tissues were dehydrated through a graded series of ethanol, cleared in terpineol, and mounted in paraffin wax. Sections of 4-5 µm were prepared from paraffin blocks by using a rotary microtome. The tissue sections were stained with hematoxylin and eosin (H&E) [31], and 3 sections of each tissue from each fish were examined by light microscopy.

#### Data analysis

Statistics were calculated with SPSS for windows version 20.0; the means value obtained in the different groups were compared by one-way ANOVA followed by Duncan's multiple range test. All results were expressed as mean values  $\pm$  SE, and the significance

level was p< 0.05 [32].

# **Results and Discussion**

The performance benefits of oxytetracycline have been established for the major livestock species (bovines, swine, chicken improving body weight gain and feed efficiency [33]. It is presumed that its effects lie in reducing the gastrointestinal tract bacteria [34, 35]. The interpretation of improvement of growth and feed efficiency due to dietary antibiotics supplementation has been subjected to wide speculation by many investigators [36]. Saleh *et al.* [37] reported that antibiotics limit microbial population numbers and their production of toxins and by-products (primarily from Gram-positive bacterial species) in the lumen of birds; they reduce the competition with the host for vital nutrients. They enhance the absorption and utilization of nutrients due to a thinning of the intestinal wall.

In the present study, the efficacy of vaccination against *A. hydrophila* was studied in control and OTC- treated *Cyprinus carpio* using challenge tests and monitoring antibody titer, specific antibody production (IgM) and the blood leucocyte pattern. The fish were vaccinated, and the immunity developed during 4 weeks before the challenge with *A. hydrophila*  $(0.1 \times 10^8 \text{ cfu})$ . The challenge was performed by i.p. injection of a virulent strain of *A. hydrophila*. The immune system of *Cyprinus carpio* responded well, and vaccination gave adequate protection against *A. hydrophila* in the control group rather than OTC- treated group. The RLP was 71.4% and 0% following the *A.hydrophila* challenge in control and OTC-treated fish, respectively (Table 2). Figure (1) represents the serum IgM levels. Comparing the ranges of IgM levels among the vaccinated and non-vaccinated fish indicates no statistically significant differences in serum IgM level in the vaccinated OTC-treated fish. Simultaneously, there was a significant decrease in the IgM levels in the non-vaccinated OTC-treated fish. Also, there was a significant increase in the non-treated vaccinated fish. In this experiment, we studied circulatory leucocytes to determine *A. hydrophila* infection's effect on OTC-treated common carp's defense reactions. Circulatory leucocytes were selected to represent defense reactions since it is known that they reflect both tissue damage [38] and antibody synthesis in fish [39]. The results of leucocytic parameters after bacterial challenge are given in Table (3). Before administration of the *A. hydrophila* challenge, control fish had a total leukocyte count (mean±SD) of (24.52±0.59)  $10^3/ \mu L(P>0.05)$ . After the challenge, there was a significant increase in total leukocyte count in the non-vaccinated (51.67±1.45) and vaccinated

 $(57.50\pm0.76)$  control group (p<0.05). In the case of vaccinated OTC-treated Cyprinus carpio, a significant increase in total

leukocyte count was observed after t h e challenge reached (30.00±1.32) compared with the -ve control.

While non-vaccinated OTC-treated fish showed no difference as compared with –ve control. Differential leucocyte counts were characterized by the predominance of lymphocytes in control fish (Table 3). Three types of leucocytes, namely lymphocytes, granulocytes and monocytes were identified in the circulating blood of *Cyprinus carpio*. The number of lymphocytes in un-treated vaccinated and OTC-treated vaccinated fish injected with  $0.1 \times 10^8$  CFU/mL of *A. hydrophila* was significantly higher than that of the control group (p<0.05). There was a significant increase in the number of granulocytes in unvaccinated and vaccinated untreated fish. On the other hand, a significantly increased number of monocytes was found after injection with 1 x 108 CFU/mL of *A. hydrophila* in all treatments (p< 0.05). The present study revealed that challenged vaccinated non-treated *Cyprinus carpio* showed a significantly higher number of circulatory leucocytes, mainly lymphocytes, as compared to the control. However, challenged non-vaccinated fish displayed a higher number of Granulocytes. These results agree with those of Harikrishnan et al. [40] where they demonstrated that *Cyprinus carpio* injected with  $10^8$  cfu/ml of *A. hydrophila* showed a significant increase in white blood

cells. In respect to the OTC-treated group, the vaccinated fish showed a slight increase in lymphocytes, decreased the number of granulocytes and IgM level (p<0.005), however, in the non-vaccinated fish there was a significant decrease in lymphocytes and monocytes.

	Type of	Challenge level	Died fish during 7 days after injection.									
Treatments	Inoculate	(cfu/fish)	0	1	2	3	4	5	6	7	Mortality (%)	RLP (%)*
-ve control	Saline	0.1 ml	-	-	-	-	-	-	-	-	0	_
INF	INF A. hydrophila		-	1	2	I	2	1	-	-	70	-
VAC	A. hydrophila	0.1 X 10 <sup>8</sup>	•	1	1	1	-	-	-	-	20	71.43
OTC+INF	A. hydrophila	0.1 X 10 <sup>8</sup>	-	2	3	1	1	1	1	-	90	-28.57
OTC+VAC+INF	A. hydrophila	hydrophila 0.1 X 10 <sup>8</sup>		1	2	-	2	2	-	-	70	0.0
*RLP (Relative level of protection) =	100 -	percent of immunized morta					X		100			

Table 2: Mortalities and relative level of protection after challenge in Cyprinus carpio treated with OTC and vaccinated aga	inst
Aeromonas hydrophila as compared to non-immunized control	

These results confirm those reported by Kuzin et al. [41], who evaluated the effect of antibiotics on suppressing lymphocyte function *in vitro*. They concluded that doxycycline caused a significant depression of the mitogenic response of both B and T lymphocytes. Antibody production by lymphocytes incubated with doxycycline was utterly depressed. Lymphocyte and granulocyte counts were elevated in vaccinated non-treated compared to non-vaccinated fish at 4 weeks post-vaccination, but not after OTC-treated group. This result agrees with Lönnström et al. [42], who investigate RLP of vaccinated European whitefish (*Coregonus lavaretus* L.) against *Aeromonas* challenge. The authors found that RLP of the vaccinated group was 99% following the *Aeromonas* challenge. The antibody levels were significantly increased after the vaccination. These results parallel those reported by many authors on different fishes and different bacterial organisms [43-45]. Moreover, Woo et al. [46] expounded that tetracyclines are known to have immunomodulatory activities. For the mice receiving the pneumococcal polysaccharide vaccine, the total antibody and IgM levels of the doxycycline group at day 7 were significantly lower than the control group.

Hematological parameters have been considered as an essential indicators of fish health [47, 48]. In the current study, the erythrocytic parameters after bacterial challenge are given in Table (4). Before the challenge with *A. hydrophila*, control fish had red blood cell count (mean $\pm$ SD) of 2.43 $\pm$ 0.1210<sup>6</sup>/ µL (*p*>0.05). After the challenge there was a significant decrease in red blood cell count in the non-vaccinated group while there was no difference between the control and the vaccinated group (*p*>0.05). After the challenge of non-vaccinated and vaccinated OTC-treated groups, there were significant decreases in red blood cell count as compared with the –ve control. Prior to challenge with the *A. hydrophila* inoculum, control fish had a PCV (mean $\pm$ SD) of 27.80 $\pm$ 0.73. Subsequently after challenge there were a significant decrease in packed cell voulme in the non-vaccinated control group while there

was no difference between the control and the vaccinated and non-treated group (p>0.05). After a challenge, there were a significant decrease in PCV in non-vaccinated and vaccinated OTC-treated groups compared with the –ve control. Before challenge with *A*. *hydrophila* inoculum, vaccinated and control fish had a mean hemoglobin content of  $11.93\pm0.09$ . after challenge there were a significant decrease in hemoglobin content in the non-vaccinated control group while there was no difference between the control and the vaccinated group fed on antibiotic free diet (p>0.05).

Groups	Total leucocyte count (10 <sup>3</sup> /µL)	Lymphocyte (10 <sup>3</sup> /µL)	Monocytes (10 <sup>3</sup> /µL)	Granulocytes (10 <sup>3</sup> /µL)	
Control	24.52±0.59 <sup>a</sup>	13.23±1.33 <sup>a</sup>	0.96±0.05 <sup>a</sup>	10.33±0.25 <sup>a</sup>	
отс	16.27±0.10 <sup>b</sup>	8.84±0.81 <sup>b</sup>	0.59±0.01 <sup>b</sup>	6.84±0.60 <sup>b</sup>	
VAC	41.21±0.64 °	16.65±1.38 °	1.29±0.13 °	23.28±1.31 °	
OTC+VAC	20.97±0.31 <sup>a</sup>	10.60±1.17 <sup>a</sup>	0.50±0.04 <sup>a</sup>	9.87±1.28 <sup>a</sup>	
INF	51.67±1.45 <sup>d</sup>	10.33±0.29 <sup>a</sup>	2.58±0.07 <sup>d</sup>	38.75±1.09 <sup>d</sup>	
OTC+INF	20.17±0.60 <sup>a</sup>	7.21±1.47 <sup>b</sup>	1.14±0.06 °	11.83±1.09 <sup>a</sup>	
VAC+ INF	57.50±0.76 <sup>d</sup>	37.95±0.50 <sup>d</sup>	2.30±0.03 <sup>a</sup>	17.25±0.23 °	
OTC+VAC+INF	30.00±1.32 °	21.00±0.92 °	1.50±0.07 <sup>c</sup>	7.50±0.33 <sup>a</sup>	

Table 3: Leucocytic parameters after challenge in Cyprinus carpio treated with OTC and vaccinated against Aeromonas hydrophila

Data represent the mean value  $\pm$  SD from 10 fish/group. For each column: the same letter displayed, the difference between the means is not statistically significant. a,b,c,d different letters, means statistically significant difference (p<0.05) between different treatments. using One way ANOVA, followed by Duncan's multiple rangetest.

Groups Red blood cell count ( 10 <sup>6</sup> / µL)		Hb (g/dL)	PCV (%)	MCV (fL)	MCH (pg)	MCHC (g/dL)
Control	2.43±0.12 <sup>a</sup>	11.93±0.09 <sup>a</sup>	27.80±0.73 <sup>a</sup>	114.96±3.31 <sup>a</sup>	49.47±1.82 <sup>a</sup>	43.02±0.86 <sup>a</sup>
отс	1.82±0.08 <sup>b</sup>	9.13±0.08 <sup>b</sup>	21.17±0.48 <sup>b</sup>	116.63±2.13 <sup>a</sup>	50.48±1.75 <sup>a</sup>	43.21±0.75 <sup>a</sup>
VAC	2.51±0.08 <sup>a</sup>	11.82±0.08 <sup>a</sup>	26.16±0.70 <sup>a</sup>	105.14±5.76 <sup>b</sup>	47.34±1.45 <sup>a</sup>	45.33±1.19 <sup>a</sup>
OTC+VAC	1.73±0.05 <sup>b</sup>	9.14±0.07 <sup>b</sup>	20.67±0.67 <sup>b</sup>	119.00±4.26 <sup>a</sup>	53.02±1.56	44.46±1.50 <sup>a</sup>
INF	1.42±0.05 °	7.65±0.08 °	16.67±0.84 °	117.54±6.10 <sup>a</sup>	53.98±1.44 <sup>b</sup>	46.41±2.05 <sup>b</sup>
VAC+ INF	2.25±0.2 <sup>a</sup>	11.19±0.11 <sup>a</sup>	24.33±0.76 <sup>b</sup>	108.27±3.59 <sup>b</sup>	49.76±0.65 <sup>a</sup>	46.21±1.65 <sup>b</sup>
OTC+INF	1.16±0.04 <sup>b</sup>	7.42±0.15 °	14.50±0.43 <sup>d</sup>	125.58±4.92 <sup>c</sup>	64.13±1.23 <sup>c</sup>	51.31±1.36 °

**Table 4:** Erythroctic parameters after challenge in Cyprinus carpio treated with OTC and vaccinated against Aeromonas hydrophila

OTC+VAC+INF	1.74±0.02 <sup>b</sup>	8.98±0.18 <sup>c</sup>	17.67±0.67 °	101.82±3.55 <sup>b</sup>	51.79±0.96 <sup>b</sup>	51.13±1.77 °
-------------	------------------------	------------------------	--------------	--------------------------	-------------------------	--------------

Data represent the mean value  $\pm$  SD from 10 fish/group. For each column: the same letter displayed, the difference between the means is not statistically significant. a,b,c,d different letters, means statistically significant difference (p<0.05) between different treatments. Using One way ANOVA, followed by Duncan's multiple range test.

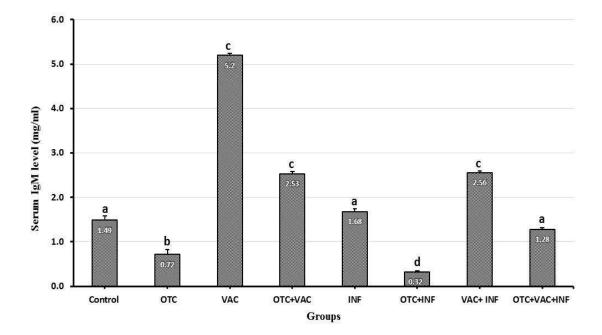

Figure (1): Serum IgM level after challenge in *Cyprinus carpio* treated with OTC and vaccinated against *Aeromonas hydrophila* as compared to non-immunized control. a,b,c,d different letters, means statistically significant difference (p<0.05) between different treatments. using One way ANOVA, followed by Duncan's multiple range test.

After challenge there were a significant decrease in Hb content in non-vaccinated and vaccinated OTC-treated groups as compared with the –ve control. Within the red blood cell indices after bacterial challenge, significantly lower MCV and higher MCH and MCHC values were reported in vaccinated and OTC-treated fish, however no significant changes in MCV and MCHC values between vaccinated untreated and control groups and higher MCH were reported. Previous studies demonstrated that the reduction in the number of erythrocytes in the blood and in the hematocrit percentage may be signs of bacterial infection [49-52]. In the present study a significantly lower number of erythrocytes, hemoglobin level and hematocrit value (p<0.05) were observed in infected non-vaccinated treated with OTC either vaccinated or non-vaccinated fish as compared to the control group. The decreased hemoglobin content may be brought about due to the swelling of RBC and poor mobilization of hemoglobin from the spleen and other hemopoeitic organs in *Ictalurus punctatus* [53]. These facts supported by the present finding that the significant decrease in erythrocyte and hemoglobin content is possibly due to hypochromic microcytic anemia caused by the bacteria. Decreased RBC counts, hematocrit and hemoglobin concentration indicate that RBCs are being destroyed by the leucocytosis activity in an erythrocytic

anemia with subsequent erythroblastosis [40].

In our experiments, the hematocrit level significantly decreased (p<0.05) in infected fish. In addition, other studies have reported that there is a significant reduction in many different parameters. For instance, the pearl spot fish *Etroplus suratensis*, when infected with (epizootic ulcerative syndrome) EUS becomes anemic, followed by a significant reduction in RBC, Hb and PCV [54]. Since fish have no lymph nodes and their bones usually have no medullary cavity, hematopoietic tissue is located in the spleen's stroma, head kidney (pronephros), and interstitium the kidney. The histopathological alterations in the hematopoietic organs of fish in response to the vaccination were observed mainly in the head kidney, kidney, and spleen. The present results revealed that the control group's head kidney consists primarily of hemopoietic and lymphoid tissue. Besides, there are interrenal and chromaffin cells (Fig. 2A) closely associated with the posterior cardinal veins. The lymphoid cells are spherical in shape; their nuclei are large round, deeply stained with hematoxylin, and central. Their cytoplasm is delicate and stains

faintly with eosin. There is also a moderate number of erythrocytes and erythroblasts. These are scattered amongst the lymphoid cells, being oval in shape and possess centrally located nuclei.

Histopathologic evaluation of the primary hematopoietic compartment of *Cyprinus carpio* fed pellets medicated with a subtherapeutic dose of oxytetracycline, the pronephros, demonstrated increased focal cell death of both stromal and parenchymal cell, reductio'n of hematopiotic elements and necrosis in lymphoid tissue. Also, chromaffin and interrenal cells showed hydropic degeneration (Fig. 2E). The pronephros of *Cyprinus carpio* experimentally infected with bacteria (Fig. 2C), revealed hyperplasia in lymphoid tissue and congestion. Pronephrous *Cyprinus carpio* treated with OTC and experimentally infected with *Aeromonas hydrophilla* showed sever degeneration in interrenal and hematopoietic tissue (Fig. 2G). Besides, fibrotic bands are associated with inflammatory cell infiltration. The vaccinated non-treated fish revealed hyperplasia of lymphoid tissue and activation of melanomarophages (Fig. 2B). While vaccinated and OTC- treated fish showed sever degenerative changes (the loss of cellular architecture). Besides, depletion of lymphatic and hematopoietic tissue (Fig. 2F). Such findings were met with those reported by Kumar and Day [55]; Soliman and Hasseib [56], Abdel-Fadeel [57].

In contrast, vaccinated and experimentally infected fish (Fig. 2D) showed mild lesions represented by hyperplasia of lymphatic and hematopiotic tissues in pronephrous. This result confirme those reported by Miyazaki [58] who reported that the histological responses of *Plecoglossus altivelis*, given an intramuscular injection of a formalin-killed bacterin *of Vibrio anguillarum* showed bacterial phagocytosis by infiltrated neutrophils and slight tissue necrosis. The histological examination of the trunk kidney of *Cyprinus carpio* treated with oxytetracycline revealed mild renal tubule damage leading to the gradual disappearance and occasional replacement of the tubule with interstitial mononuclear cells (Fig. 3E). In addition, some renal corpuscles degenerated displayed atrophy or dilatation in glomerular capillary, and areas of hemorrhage were detected between renal tubules.

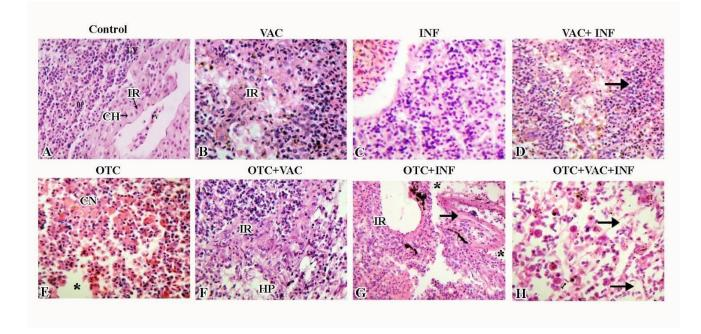

Figure (2): Section of head kidney of *Cyprinus carpio* (A) control group, showing lymphoid (LY), hemopoietic (HP) tissue, and interrenal tissue (IR). (B) *Cyprinus carpio* immunized with *Aeromonas hydrophilla* vaccine displays proliferation lymphocytes and normal interrenal tissue (IR). (C) *Cyprinus carpio* experimentally infected with Aeromonas hydrophilla, revealed hyperplasia in lymphoid tissue (D) *Cyprinus carpio* during challenge test after vaccination revealed proliferation of lymphocytes (arrow) (E)Section of head kidney of *Cyprinus carpio* fed pellets medicated with sub-therapeutic dose of oxytetracycline, showing reduction of lymphoid elements and focal cell death (\*). Besides, coagulative necrosis (CN) of hematopoietic tissue. (F) Section of the head kidney of OTC-treated *Cyprinus carpio* immunized with *Aeromonas hydrophilla* vaccine. The revealed proliferation of lymphoid tissue and normal appearance of renal tubules besides mild depletion in hematopoietic tissue (HP). (G) Section of a head kidney of *Cyprinus carpio* treated with *Aeromonas hydrophilla*, revealed fibrotic bands associated with inflammatory cell infiltration (arrow). Besides, sever atrophy in interrenal tissue (IR) and depletion of hematopoietic tissue and hypocellularity of lymphoid tissue beside mutiblication of bacteria (arrow). (Magnification:400X)

The kidney of *Cyprinus carpio* experimentally infected with bacteria (Fig. 3C) revealed necrotic renal tubules hemorrhagic areas between degenerated renal tubules. Besides, marked mononuclear cell infiltration and Hyaline material (amyloidosis): orange-red deposits of amyloid, an abnormal accumulation of breakdown products of proteinaceous material that can collect within cells tissues. The most marked lesions detected in kidney tissue of *Cyprinus carpio* treated with OTC and experimentally infected with

*Aeromonas hydrophilla* were focal depletion of hematopoietic tissue and atrophy in renal corpuscle (Fig. 3G). The vaccinated non-treated fish showed that some renal tubules disappeared and were replaced with interstitial and lymphoid tissue (Fig. 3B).

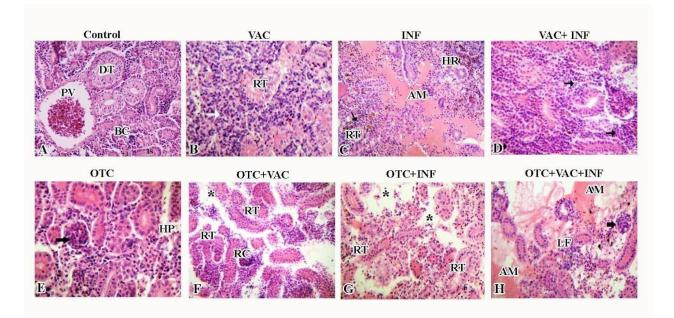

Figure (3): Section of trunk kidney of *Cyprinus carpio* (A) control *Cyprinus carpio* shows Bowman's capsule (BC) enclosing the glomerulus and section in the posterior cardinal vein (PV). Also, a portion of the distal tubule (DT). (B) fish immunized with *Aeromonas hydrophilla* vaccine. Showing Infiltration of mononuclear cells (arrow) between renal tubules (RT). (C) *Cyprinus carpio* experimentally infected with Aeromonas hydrophilla, showing hemorrhagic areas (HR) between degenerated renal tubules (RT) and marked amyloidosis (AM). Besides marked mononuclear cell infiltrations (arrow). (D) *Cyprinus carpio* during the challenge test after vaccination. revealed marked hyperplasia in lymphatic elements (arrow). (E) *Cyprinus carpio* fed pellets medicated with a sub-therapeutic dose of oxytetracycline, showing atrophy glomerulus with renal space reduction (arrow). Besides, depletion of hematopoietic tissue (HP). (F) *Cyprinus carpio* immunized with *A. hydrophilla* vaccine and treated with OTC, showing severe degenerated renal corpuscles (RC) and necrotic renal tubules (RT). Besides depletion of hematopoietic tissue (asterisk) (G) *Cyprinus carpio* treated with OTC and experimentally infected with *A. hydrophilla*, revealed severe degeneration of renal tubule (RT), focal depletion of hematopoietic tissue (\*) (H) OTC-treated *Cyprinus carpio* during challenge test after vaccination. Revealed marked amyloidosis (AM), atrophy of renal corpuscle (arrow), and lymphatic infiltration (LF) between the renal tubules. (Magnification:400X)

Besides, focal activation of melanomacrophages (Fig. 3B). While vaccinated and OTC-treated fish revealed marked degeneration in renal tubules and focal depletion of the hematopoietic tissue. Besides, severe amyloidosis (Fig. 3F). The present work's result coincided with those of Ellis [59] and Bromage et al. [60], who observed the proliferation of lymphocytes and plasma cells in the kidney after vaccination. Also, Badran et al. [61] investigated A. hydrophila bacterin's effect

on the head kidney and spleen of Nile tilapia. They found activation of Melanomacrophage centers and an increase in melanin density within macrophages with a proliferation of lymphocytes. Moreover, Lin et al. [62] reported that a single vaccination of three combined inactivated bacteria into cobia elicited specific antibodies and proliferation of lymphatic tissue, leading to the protection of fish against the antigen. Concerning the OTC-treated group's immunization, the results revealed depletion of hematopoietic tissue, congestion and hemorrhage, and deposition of the hyaline cast in the head kidney and posterior kidney. The histopathological alteration of the spleen revealed congestion and atrophy of melanomacrophage centers. This is in accordance with the results obtained by Costa et al. [63], who evaluated the impact of tetracycline administered orally in daily doses on the immune and hematopoietic systems of rabbits and concluded that this antibiotic causes the depletion of the immune system which was intensified if the drug was used for a prolonged period and in higher doses.

Spleen from control fish revealed no clear distinction between the red pulp and white pulp (Fig. 4A). The parts rich in erythrocytes and those rich in lymphocytes are intermingled. Granules, stained yellowish-brown by HE are frequently present. These granules are produced after the degradation of senescent erythrocytes and are known as hemosiderin. In OTC-treated fish, lymphoid cells were mildly depleted from many white pulp areas. Hemorrhages in the spleen were noted as a dark pigment (hemosiderin pigments) derived from hemoglobin and nucleated erythrocytes (Fig. 4E). The spleen of *Cyprinus carpio* experimentally infected with bacteria revealed degenerative changes associated with marked lymphatic infiltration and depletion in white pulps (Fig. 4 C). The most marked lesions detected in splenic tissue of *Cyprinus carpio* treated with OTC and experimentally infected with *Aeromonas hydrophilla* were mild degeneration in spleen architecture accompanied by inflammatory infiltrate (Fig. 4 G). The vaccinated non-treated fish Revealed mild activation on melanomacrophage centers. Besides, hyperplasia of lymphoid tissue (Fig. 4B). While vaccinated and OTC-treated fish revealed sever degenerative changes in spleen (the loss of cellular architecture). Besides lymphatic infiltration and hemorrhages in spleen where dark pigment derived from hemoglobin and nucleated erythrocytes was detected (Fig. 4F).

On the whole, our results show that infection had a severe histopathological alteration on lymphoid organs even in vaccinated. Moreover, non-vaccinated OTC-treated fish revealed extensive bacterial multiplication and tissue necrosis. These results agreed with those reported by Rijkers et al. [64] and Gaikowski et al. [65], who revealed that Oxytetracycline causes depletion of the immune system, which makes the fish more susceptible to infection.

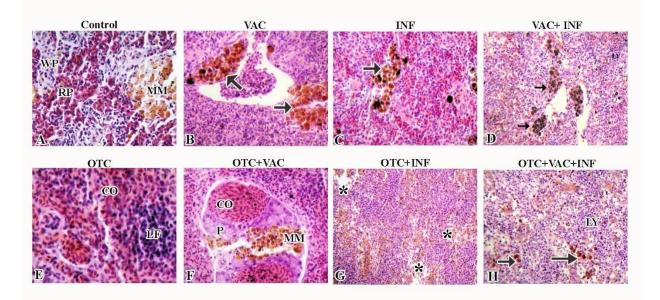

**Figure 4:** Section of spleen Cyprinus carpio, (A) control group showed white pulp (WP), red pulp (RP), melanomacrophage centers (MM). (B) *Cyprinus carpio* immunized with *Aeromonas hydrophilla* bacterin revealed marked hyperplasia of lymphocytes and mild activation of melanomacrophage centers (arrows). (C) *Cyprinus carpio* experimentally infected with Aeromonas hydrophilla, displayed mild depletion in white pulp and melanomacrophage centers' activation (arrow). (D) *Cyprinus carpio* during the challenge test after vaccination. Revealed marked lymphatic infiltration. (E) *Cyprinus carpio* fed pellets medicated with a sub-therapeutic dose of oxytetracycline, showing hemorrhages in the spleen. Besides, depletion in lymphatic elements. (F) *Cyprinus carpio* immunized with *Aeromonas hydrophilla* vaccine and treated with OTC, displays severe congestion (CO) and mild activation of melanomacrophage centers (MM). (G) *Cyprinus carpio* treated with OTC and experimentally infected with Aeromonas hydrophilla, revealed severe degeneration in spleen architecture. (H) Section of spleen of OTC-treated *Cyprinus carpio* during challenge test after vaccination. Revealed degenerative changes in the spleen (the loss of cellular architecture). Besides hemorrhages in the spleen, where dark pigment derived from hemoglobin and nucleated erythrocytes are visible (arrows). (Magnification: 400X; except G: 200X)

# Conclusion

From the present study, it could be concluded that the use of sub-therapeutic levels of oxytetracycline in fish production to enhance growth performance showed many alterations in immunological, hematological, and histological parameters under investigation. It is clear that fish fed on OTC supplemented diet showed a significant decrease in erythrocyte and leukocyte numbers plasma IgM level. Moreover, histopathological changes in most tissues may be due to the enhancement of lipid peroxidation by OTC. Also, the present results suggest that OTC interferes with the vaccine's immune effect if given at the usual concentrations used for feed additives. A deep concern must be taken to reduce the use of antibiotics in the feed of animals. This excessive use of antibiotics is developing an increase in microbial resistance to antibiotics and the presence of antibiotic residues in animal products is a matter of public health importance.

#### References

- [1] Nguyen KV, Thi Do NT, Chandna A, Nguyen TV, Pham CV, Doan PM, et al. Antibiotic use and resistance in emerging economies: a situation analysis for Viet Nam. BMC Public Health [Internet]. Springer Science and Business Media LLC; 2013;131.
- [2] Mesalhy Aly S, Albutti A. Antimicrobials Use in Aquaculture and their Public Health Impact. Journal of Aquaculture Research & Development. 2014; 54.
- [3] Nau R, Tauber S. Immunomodulatory Properties of Antibiotics. Current Molecular Pharmacology. 2008 Jan 1;11: 68–79.
- [4] Pils JR and Laird DA. Sorption of tetracycline and chlortetracycline on K-and Ca-saturated soil clays, humic substances, and clayhumic complexes. *Environmental science & technology*, 2007 416, 1928-1933.
- [5] Landers TF, Cohen B, Wittum TE, and Larson EL. A review of antibiotic use in food animals: perspective, policy, and potential. *Public health reports*, 2012; *127*1, 4-22.
- [6] <u>Stokstad ELR and Jukes TH. Further observations on the animal protein factor. *Proceedings of the Society of Experimental Biology* <u>and Medicine.1950; 73: 23-528.</u></u>
- [7] Frost AJ. Antibiotics and animal production. p. 181-194. In J. B. Woolcock JB ed., World Animal Science Microbiology of Animals and Animal Products, *Elsevier, New York*. 1991.
- [8] Mitchell JM, Griffiths MW, McEwen SA, McNab WB and Yee AJ. Antimicrobial drug residues in milk and meat: causes, concerns, prevalence, regulations, tests, and test performance. J. Food Prot. 61:742-756.
- [9] Hoeben, D, Burvenich C and Heyneman R. 1998. Antibiotics commonly used to treat mastitis and respiratory burst of bovine polymorphonuclear leukocytes. J. Dairy Sci. 1998; 81:403–410.
- [10] <u>Schnappinger D, and Hillen W. Tetracyclines: antibiotic action, uptake, and resistance mechanisms. Archives of microbiology.</u> 1996; 1656, 359-369.
- [11] Schwarz S, Roberts MC, Werckenthin C, Pang Y and Lange C. Tetracycline resistance in Staphylococcus spp. from domestic and pet animals. Vet. Microbiol. 1998; 63: 217–228.
- [12] Anonym. The Use of Drugs in Food Animals, Benefits and Risks. Committee on Drug Use in Food Animals, *National Academy Press, Washington, D.C.*, 276 pp. 1999.
- [13] Phillips I, Casewell M, Cox T, De Groot B, Friis C, Jones, R, & Waddell J. Does the use of antibiotics in food animals pose a risk to human health? A critical review of published data. *Journal of Antimicrobial Chemotherapy*. 2004; 531, 28-52.
- [14] Yadav S, and Jha R. Strategies to modulate the intestinal microbiota and their effects on nutrient utilization, performance, and health of poultry. *Journal of animal science and biotechnology*. 2019; *10*1, 1-11.
- [15] Newman SG. 1993. Bacterial vaccines for fish. Annu Rev Fish Dis., 3: 145-185.
- [16] Thune RL, Stanley LA and Cooper K.. Pathogenesis of Gram-negative bacterial infections in warm water fish. Annu RevFish Dis. 1993; 3: 37-68.
- [17] Sukenda KA, and Hidayatullah D. Efficacy of whole cell vaccine Aeromonas hydrophila on catfish broodstock and it's offspring resistance against motile aeromonad septicemia (MAS). Jurnal Akuakultur Indonesia. 2017; 5:16(1):92.
- [18] Gallani SU, Valladão, GMR, Assane IM, de Oliveira Alves L, Kotzent S, Hashimoto, DT, & Pilarski F. Motile Aeromonas septicemia in tambaqui Colossoma macropomum: Pathogenicity, lethality and new insights for control and disinfection in aquaculture. *Microbial Pathogenesis*. 2020; 149: 104512.

- [19] Krovacek K, Pasquale V, Baloda SB, Soprano V, Conte M, & Dumontet S. Comparison of putative virulence factors in Aeromonas hydrophila strains isolated from the marine environment and human diarrheal cases in southern Italy. *Applied and environmental* microbiology. 1994; 604, 1379-1382.
- [20] <u>Assefa A, and Abunna F. Maintenance of fish health in aquaculture: review of epidemiological approaches for prevention and control of infectious disease of fish. Veterinary medicine international, 2018.</u>
- [21] Shotts EB, & Rimler R. Medium for the isolation of Aeromonas hydrophila. Applied Microbiology. 1973; 264, 550-553.
- [22] Glunder G, and Siegmann O. Occurrence of Aeromonas hydrophila in slid birds. Avian pathol. 1989; 18: 685-695.
- [23] Bisgaard M, Bianucci F, and Sacchetti R. Prevalence of Aeromonas spp. In surface waters Wal. Environ. Res. 1995; 67 7: 1060-1064.
- [24] Badran AF. Oral vaccination of freshwater fish: A Field application of wet-packed whole Aeromonas hydrophil cells bacterin for oral vaccination of intensive culture of Oreochromis niloticus. Zagazig Vet. 1991; 191: 145-154.
- [25] Bugno A, Saes DPS, Almodovar AAB, Dua K, Awasthi R, Ghisleni DDM, & Pinto TD JA. Performance survey and comparison between rapid sterility testing method and pharmacopoeia sterility test. *Journal of pharmaceutical innovation*. 2018; 131, 27-35.
- [26] Stoskopf MK. Clinical pathology in fish medicine. W.B. Saunders Company, Hartcourt Brace Jovanourah Inc. 1993
- [27] Drabkin D, Standardization of hemoglobin measurements. Am. J. Med. Sci. 1949; 217-710.
- [28] <u>Natt MP, and Herrick CA. A new blood diluent for counting the erythrocytes and leukocytes of the chicken. *Poultry Science*. 1952; 31: 735-738.</u>
- [29] Wintrobe MM. Clinical hematology 6th EDs. In: Lea and Febriger, Philadelphia, Liberary of Congress, Print USA. 1967
- [30] <u>Huffman PA, Arkoosh MR, and Casillas E. Characteristics of peripheral blood cells from rainbow trout evaluated by particle</u> <u>counter image analysis and hemocytometric techniques. J. Aquat. Anim. Health.</u> 1997; 9: 239-248.
- [31] Cardiff RD, Miller CH, and Munn R. Manual hematoxylin and eosin staining of mouse tissue sections. Cold Spring Harbor Protocols, 2014; 1(6): pdb-rot073411.
- [32] Field AP. Discovering statistics using SPSS for windows: advanced techniques for the beginner. London: Sage publications. 2000.
- [33] Dibner JJ, and Richards JD. Antibiotic growth promoters in agriculture: history and mode of action. *Poultry Science*. 2005; 84: 634–643.
- [34] Gaskins HR, Collier CT, and Anderson D. Antibiotics as growth promotants: mode of action. *Animal Biotechnology*. 2002; 13: 29– 42.
- [35] Collier CT, Smiricky-Tjardes MR, Albin, DM, Wubben JE, Gabert VM, Deplancke B, Bane D, Anderson DB, and Gaskins, H.R. Molecular ecological analysis of porcine ileal microbiota responses to antimicrobial growth promoters. *Journal of Animal Science*. 2003; 81: 3035–3045.
- [36] Caston LJ, and Leeson S. The response of broiler turkeys to flavomycin. Can. J. Anim. Sci. 1992; 72: 445-448.
- [37] Saleh AA, Amber K, & Mohammed A.A. Dietary supplementation with avilamycin and *Lactobacillus acidophilus* effects growth performance and the expression of growth-related genes in broilers. *Animal Production Science*. 2020; 6014, 1704-1710.
- [38] Finn JP, and Nielsen NO. An inflammatory response of rainbow trout. J. Fish Biol. 1971; 3: 463-478.
- [39] Rahkonen R, Pasternack M, Pohjanvirta T, Pylkkö P, and Lindèn J. Experiments with A poject 1-Fural furunculosis vaccine.
   Finnish Game and Fisheries Research Institute. *Kalatutkimuksia- Fish under sökningar*. 1996; 111: 1–23.

- [40] Harikrishnan R, Rani MN, & Balasundaram, C. Hematological and biochemical parameters in common carp, Cyprinus carpio, following herbal treatment for *Aeromonas hydrophila* infection. *Aquaculture*. 2003; 2211-4, 41-50.
- [41] <u>Kuzin II, Snyder JE, Ugine GD, Wu D, Lee S, Bushnell T, Insel A. Tetracyclines inhibit activated B cell function. *International* <u>Immunology</u>. 2001; 13 7: 921-931.</u>
- [42] Lönnström LG, Rahkonen R, Lundén T, Pasternack M, Koskela J, Gröndahl A. Protection, immune response and side-effects in European whitefish (Coregonus lavaretus L.) vaccinated against vibriosis and furunculosis. Aquaculture. 2001; 200(3-4):271-84.
- [43] <u>Bebak-Williams J, and Bullockn JL. Vaccination against Furunculosis in Arctic Char: Efficacy of a Commercial Vaccine.</u> Journal of Aquatic Animal Health. 2002; 14: 294-297.
- [44] Pasnik DJ, Evans JJ, and Klesius PH. Passive immunization of Nile tilapia *Oreochromis niloticus* provides significant protection against *Streptococcus agalactiae*. Fish and Shellfish Immunology. 2006; 214: 365-371.
- [45] Ji R, Zou W, Hu S, and Yan Q. Vaccination in three different ways against vibriosis of Seriola dumerili caused by Vibrio hollisae. Chinese Journal of Oceanology and Limnology. 2008; 26: 233-237
- [46] Woo PC, Tsoi HW, Wong LP, Leung HC, and Yuen KY. Antibiotics modulate vaccine-induced humoral immune response. Clin Diagn Lab Immunol. 1999; 66: 832-837.
- [47] Chen CY, Wooster GA and Bowser PR. Comparative blood chemistry and histopathology of tilapia infected with *Vibrio vulnificus* or *Streptococcus iniae* or exposed to carbon tetrachloride, gentamicin, or copper sulphate. Aquaculture. 2004; 239:421-443.
- [48] Martins ML, Pilarsky F, Onaka EM, Nomura DT, Fenerick J, Ribeiro K, Miyazaki DMY, Castro MP, and Malheiros EB. Hematologiae resposta inflamatória aguda em *Oreochromis niloticus* Osteichthyes: Cichlidae submetida aos estímulos único e consecutive de estresse de captura. Bolm Inst. Pesca, São Paulo. 2004; 30:71-80.
- [49] McNulty ST, Klesius PH, Shoemaker CA, and Evans JJ. Hematological changes in Nile tilapia Oreochromis niloticus infected with <u>Streptococcus iniae</u> by nare inoculation. J. World Aquacult. Soc. 2003; 34:418-422.
- [50] <u>Yildiz, HY, Bekcan, S, Benli, ACK, and Akan M. Some blood parameters in the eel Anguilla anguilla spontaneously infected with</u> Aeromonas hydrophila. Isr. J. Vet. Med. 2005; 60: 91-92.
- [51] Shoemaker CA, Lim C, Yildirim-Aksoy M., Welker TL, and Klesius P. Growth response and acquired resistance of Nile tilapia, Oreochromis niloticus L. that survived Streptococcus iniae infection. Aquacult. Res. 2006; 37:1238-1245.
- [52] Bektas S, and Ayik O. Hematological parameters and erythrocyte osmotic fragility in Rainbow trout, Oncorhynchus mykiss, experimentally infected with Pseudomonas Putida. Journal of Fisheries and Aquatic Science. 2009; 45: 246-253.
- [53]Scott AL, and Rogers WA. Hematological effects of prolonged sublethal hypoxia on channel catfish *Ictalurus punctatus* Rafinesque. J. Fish Biol. 1981; 18, 591–601.
- [54] Pathiratne A, and Rajapakshe W. Hematological changes associated with epizootic ulcerative syndrome in the Asian cichlid fish Etroplus suratensis. Asian Fish. Sci. 1998; 11, 203–211.
- [55] Kumar D. and Day RK. Bacterial Septicaemia in silver carp Hypophthalmichthys Molitrix Valenciennes. Veterinarski Arhiv. 1998; 586: 277-283.
- [56] Soliman MK, and Hasseib MM. Comparative histopathological studies on the effect of some Gram-Negative bacteria in fish. *Egypt. J. Comp. Patholo. Clin. Pathol.* 1990; 32

- [57] Abdel-Fadeel I. studies on motile Aeromonas Septicaemia among fresh-water fishes PhD thesis Faculty of Veterinary Medicine, Suez Canal University. 1993
- [58] <u>Miyazaki T. A histological study of the response to challenge with vibriosis in ayu, *Plecoglossus altivelis* Temminck and Schlegel, vaccinated by immersion and injection with Vibrio anguillarum bacterin. Journal of Fish Diseases. 1987; 106, 445-452.</u>
- [59] Ellis AE. The leucocytes of fish. J. Fish Biol. 1977; 11:453-491.
- [60] Bromage ES, Kaattari IM, Zwollo P, and Kaattari SL. Plasmablast and plasma cell production and distribution in trout immune tissues. The Journal of Immunology. 2004; 17312, 7317-7323.
- [61]Badran AF, Eissa IA, and Eisa MS. Studies on the role of lymphoid organs in the antibody production and protection of Nile tilapia against infection with *Aeromonas hydrophila*. Zag. Vet. J. 1993; 21 2: 153-160.
- [62] Lin JH, Chen T, Chen M, Chen H, Chou R, Chen T, Su, M and Yang Y. Vaccination with three inactivated pathogens of cobia Rachycentron canadum stimulates protective immunity. Aquaculture. 2006; 255: 125–132.
- [63] <u>Costa E, Uwiera, R. R., Kastelic, J. P., Selinger, L. B., & Inglis, G. D. 2011. Non-therapeutic administration of a model</u> antimicrobial growth promoter modulates intestinal immune responses. Gut pathogens, 31, 14.
- [64] <u>Rijkers GT, Teunissen AG, Van Oosterom R, and Van Muiswinkel, WB. The immune system of cyprinid fish. The immunosuppressive effect of the antibiotic oxytetracycline in carp *Cyprinus carpio* L. Aquaculture. 1980; 19: 177-189.</u>
- [65] Gaikowski MP, Wolf JC, Endris, RG and Gingerich, W.H. Safety of Aquaflorv Florfenicol; 50% type-A medicated article administered in feed to channel catfish, *lctalurus punctatus. Toxicologic Pathology*. 2003; 31: 689-697.